

Heptanol-induced corneal erosion in rabbits

Comparative Biosciences, Inc. 786 Lucerne Drive Sunnyvale, CA 94085 Telephone: 408.738.9260 www.compbio.com



Heptanol-induced corneal erosion in rabbits

- A uniform lesion is induced unilaterally in NZW rabbits by application of heptanol which erodes the corneal epithelium
- Lesion heals over a 3-4 day period
- Test articles may either enhance or retard reepithelization of the lesion
- Parameters
 - Pachymetry
 - Fluorescein staining with photography of the cornea
 - Measurement of lesion area



Heptanol-induced corneal erosion in rabbits

 Thickness increases between Day 0 and 3, then decreases and returns to normal in about 7 days

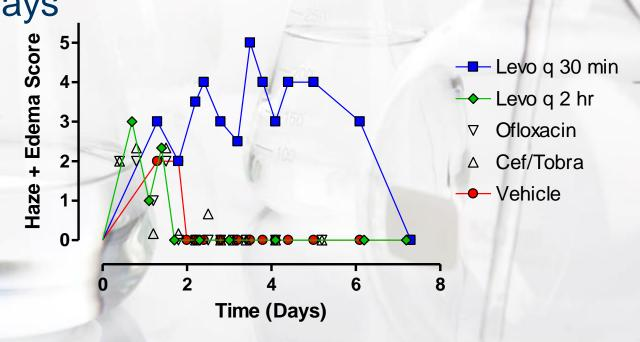

Pachymetry-corneal thickness

 Thickness increases between Day 0 and 3, then decreases and returns to normal in about 7 days

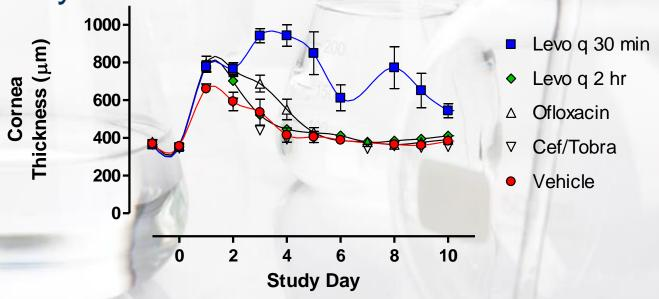

Lesion diameter

- Lesion diameter decreases between Day 0 and 3, returning to normal in about 3-4 days
- Certain agents retard healing, while some may somewhat enhance healing

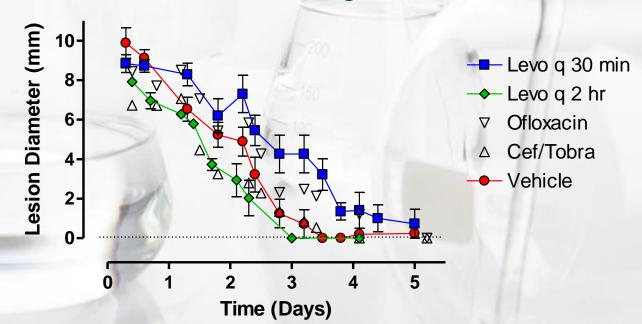

Lesion area

- Lesion area decreases between Day 0 and 3, returning to normal in about 3-4 days
- Certain agents retard healing and some slightly enhance healing

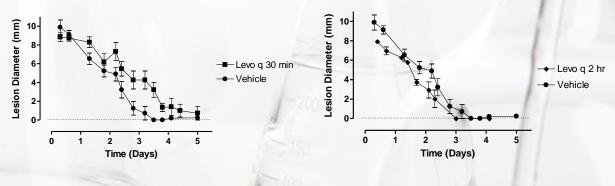

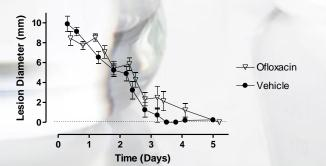

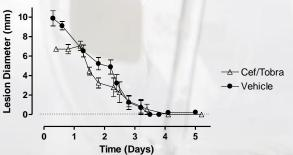



Corneal erosion healing

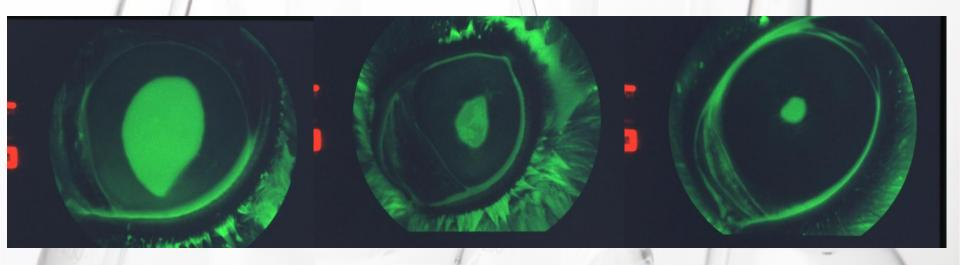

Day 0 Day 1 Day 2

- Day 0: There is a large focal lesion immediately post surgically
- Day 1: The erosion is partially healed
- Day 2: The erosion nearly healed

Summary

- Heptanol-induced model of corneal erosion
 - Consistently sized corneal lesion
 - Lesion heals within 3-4 days
 - Corneal thickness increases between Day 0 and 3 and returns to normal in about 1 week
 - Agents may enhance or retard healing